



CrossMark

Pulmonary veno-occlusive disease

David Montani^{1,2,3}, Edmund M. Lau^{2,3,4}, Peter Dorfmueller^{1,2,5},
Barbara Girerd^{1,2,3}, Xavier Jais^{1,2,3}, Laurent Savale^{1,2,3}, Frederic Perros^{1,2,3},
Esther Nossent^{1,2,5}, Gilles Garcia^{1,2,3}, Florence Parent^{1,2,3}, Elie Fadel^{1,3,6},
Florent Soubrier⁷, Olivier Sitbon^{1,2,3}, Gérald Simonneau^{1,2,3}
and Marc Humbert^{1,2,3}

Number 4 in the series "Rare pulmonary diseases and orphan drugs"
Edited by S. Harari and M. Humbert

Affiliations:

¹Univ Paris-Sud, Faculté de Médecine, Université Paris-Saclay, Le Kremlin Bicêtre, France.

²AP-HP, Service de Pneumologie, Hôpital Bicêtre, Le Kremlin Bicêtre, France.

³Inserm UMR_S 999, Centre Chirurgical Marie Lannelongue, Le Plessis Robinson, France.

⁴University of Sydney, Sydney Medical School, Dept of Respiratory Medicine, Royal Prince Alfred Hospital, Camperdown, Australia.

⁵Service d'anatomo-pathologie, Centre Chirurgical Marie Lannelongue, Le Plessis Robinson, France.

⁶Service de Chirurgie Thoracique, Centre Chirurgical Marie Lannelongue, Le Plessis Robinson, France.

⁷Univ Pierre et Marie Curie-Paris 6, Laboratoire d'Oncogénétique et Angiogénétique Moléculaire, UMRS 956 INSERM, Groupe Hospitalier Pitié-Salpêtrière, Paris, France.

Correspondence:

Marc Humbert, Université Paris-Sud, Centre National de Référence de l'Hypertension Pulmonaire Sévère, Service de Pneumologie, Hôpital Bicêtre, 78, Rue du général Leclerc, 94270 Le Kremlin-Bicêtre, France.
E-mail: marc.humbert@aphp.fr

ABSTRACT Pulmonary veno-occlusive disease (PVOD) is a rare form of pulmonary hypertension (PH) characterised by preferential remodelling of the pulmonary venules. In the current PH classification, PVOD and pulmonary capillary haemangiomatosis (PCH) are considered to be a common entity and represent varied expressions of the same disease. The recent discovery of biallelic mutations in the *EIF2AK4* gene as the cause of heritable PVOD/PCH represents a major milestone in our understanding of the molecular pathogenesis of PVOD. Although PVOD and pulmonary arterial hypertension (PAH) share a similar clinical presentation, with features of severe precapillary PH, it is important to differentiate these two conditions as PVOD carries a worse prognosis and life-threatening pulmonary oedema may occur following the initiation of PAH therapy. An accurate diagnosis of PVOD based on noninvasive investigations is possible utilising oxygen parameters, low diffusing capacity for carbon monoxide and characteristic signs on high-resolution computed tomography of the chest. No evidence-based medical therapy exists for PVOD at present and lung transplantation remains the preferred definitive therapy for eligible patients.



@ERSpublications

Recent advances such as discovery of the genetic basis of PVOD will pave way for future translational research <http://ow.ly/YldhC>

Editorial comment in: *Eur Respir J* 2016; 47: 1334–1335.

Previous articles in this series: **No. 1:** Collard HR, Bradford WZ, Cottin V, *et al.* A new era in idiopathic pulmonary fibrosis: considerations for future clinical trials. *Eur Respir J* 2015; 46: 243–249. **No. 2:** Ryerson CJ, Cottin V, Brown KK, *et al.* Acute exacerbation of idiopathic pulmonary fibrosis: shifting the paradigm. *Eur Respir J* 2015; 46: 512–520. **No. 3:** Harari S, Torre O, Cassandro R, *et al.* The changing face of a rare disease: lymphangiomyomatosis. *Eur Respir J* 2015; 46: 1471–1485.

Received: Jan 06 2016 | Accepted after revision: Feb 04 2016 | First published online: March 24 2016

Conflict of interest: Disclosures can be found alongside the online version of this article at erj.ersjournals.com

Copyright ©ERS 2016

Introduction

Pulmonary hypertension (PH) is a haemodynamic state of the pulmonary circulation defined by a mean pulmonary artery pressure (mPAP) ≥ 25 mmHg [1]. Pulmonary veno-occlusive disease (PVOD) represents a rare form of PH characterised by preferential involvement of the pulmonary venous system [2, 3]. The pathological hallmark is obliteration of small pulmonary veins by fibrous intimal thickening and patchy capillary proliferation [4]. Similar to other types of obstructive pulmonary vascular diseases, PVOD results in a progressive increase in pulmonary vascular resistance, culminating in right heart failure and death [5].

The first detailed clinical and pathological description of PVOD was attributed to the German physician J. Hora more than 80 years ago [6]. However, it was not until 1966 that the term of PVOD was coined by HEATH *et al.* [7], who recognised that PVOD was a distinct entity from so-called “primary pulmonary hypertension” (now termed idiopathic pulmonary arterial hypertension (PAH)). Recently, a major milestone in our understanding of PVOD was achieved with the discovery that biallelic mutations of the *EIF2AK4* (*eukaryotic translation initiation factor 2 alpha kinase 4*) gene are responsible for heritable PVOD [8]. Despite significant strides in our knowledge of the genetic, cellular and molecular basis of PVOD over the past decade, it remains classically an orphan lung disease without any proven efficacious drug therapies. Lung transplantation remains the destination therapy for eligible patients. This review aims to provide a comprehensive state-of-the-art update on PVOD.

PVOD in the current PH classification system

The current classification system from the fifth World Symposium on PH (Nice, 2013) and the 2015 European Society of Cardiology (ESC)/European Respiratory Society (ERS) guidelines on the diagnosis and management of PH divides PH into five main groups according to shared pathophysiology, clinical features and therapeutic approaches (table 1) [1, 5, 9]. Group 1 PH consists of PAH and its various subtypes such as idiopathic, heritable and drug-induced PAH as well as those associated with connective tissue disease, HIV infection, portal hypertension, congenital heart disease and schistosomiasis. Although PVOD is classified as belonging to group 1 PH, it has been given a special subgroup designation of group 1' under the unified entity of PVOD/pulmonary capillary haemangiomatosis (PCH). Previously regarded by some as different entities, current evidence supports the concept that PVOD and PCH are in fact varied expressions of the same disorder. Indeed, clinico-pathological studies indicate marked overlap in the histological findings of PVOD and PCH [10], and their clinical and radiographic findings are virtually indistinguishable [11–13]. The notion of a common disorder is further emphasised by the recent discovery that mutations in the *EIF2AK4* gene are responsible for heritable cases of both PVOD and PCH [8, 14].

PVOD and PCH have been given the subgroup designation of group 1' in order to highlight both similarities and important differences with PAH. In general, the clinical presentation and haemodynamic findings of PVOD/PCH and PAH are similar, but the clinical course of PVOD/PCH is usually more aggressive [15]. Importantly, PVOD/PCH typically demonstrate a poor response to PAH therapy and the use of PAH drugs is associated with a potential risk of life-threatening pulmonary oedema [16]. The 2015 ESC/ERS guidelines [1] have proposed further refinements to the classification of group 1' PVOD/PCH with an expanded subclassification to include idiopathic, heritable, drug and toxins-induced, and associated forms of PVOD (table 1). As PVOD and PCH are currently considered to be the same disorder, we have chosen to use the term PVOD to represent the entity of PVOD/PCH throughout this review.

Histological features

The defining pathological feature of PVOD is the diffuse involvement of venules and septal veins in a vasculopathy characterised by intimal fibrosis resulting in luminal narrowing or obliteration (figure 1) [4, 17]. The massive involvement of small pre-septal venules with occlusive or near occlusive fibrous thickening of the intima is usually considered necessary for the diagnosis of PVOD, since moderate fibrous changes and “arterialisation” of pulmonary veins can be seen in other forms of long standing pulmonary venous hypertension such as mitral stenosis [17]. In PVOD, intimal remodelling of veins and venules may range from loose fibrous tissue with variable cellularity to dense, paucicellular, sclerotic lesions. It is conceivable that such variations reflect different stages in the evolution of vascular lesions. Elastic fibres within the venous wall may display calcium incrustations, which appear as black pigment-like deposits. Small granulomas containing giant cells that show phagocytosis of degraded elastic fibres are regularly encountered in the vicinity of small veins and sometimes arteries.

Alveolar capillaries in PVOD are typically dilated and engorged due to downstream obstruction, and frank angioproliferation may even occur to produce capillary lesions indistinguishable from PCH (figure 1) [18]. Pulmonary and pleural lymphatics are also dilated. In a pathological series of specimens from 35 patients diagnosed with either PVOD (n=30) or PCH (n=5), LANTUEJOL *et al.* [10] demonstrated that 73% of PVOD patients displayed PCH-like angioproliferative lesions. Occluding venous lesions were also found in

TABLE 1 Classification of pulmonary hypertension according to European Society of Cardiology/European Respiratory Society Guidelines

1 Pulmonary arterial hypertension

- 1.1 Idiopathic
- 1.2 Heritable
 - 1.2.1 *BMPR2* mutation
 - 1.2.2 Other mutations
- 1.3 Drugs and toxins induced
- 1.4 Associated with:
 - 1.4.1 Connective tissue disease
 - 1.4.2 HIV infection
 - 1.4.3 Portal hypertension
 - 1.4.4 Congenital heart disease
 - 1.4.5 Schistosomiasis

1' Pulmonary veno-occlusive disease and/or pulmonary capillary haemangiomas

- 1'.1 Idiopathic
- 1'.2 Heritable
 - 1'.2.1 *EIF2AK4* mutation
 - 1'.2.2 Other mutations
- 1'.3 Drugs, toxins and radiation induced
- 1'.4 Associated with:
 - 1'.4.1 Connective tissue disease
 - 1'.4.2 HIV infection

1'' Persistent pulmonary hypertension of the newborn**2 Pulmonary hypertension due to left heart disease**

- 2.1 Left ventricular systolic dysfunction
- 2.2 Left ventricular diastolic dysfunction
- 2.3 Valvular disease
- 2.4 Congenital/acquired left heart inflow/outflow tract obstruction and congenital cardiomyopathies
- 2.5 Congenital/acquired pulmonary vein stenosis

3 Pulmonary hypertension due to lung diseases and/or hypoxia

- 3.1 Chronic obstructive pulmonary disease
- 3.2 Interstitial lung disease
- 3.3 Other pulmonary diseases with mixed restrictive and obstructive pattern
- 3.4 Sleep disordered breathing
- 3.5 Alveolar hypoventilation disorders
- 3.6 Chronic exposure to high altitude
- 3.7 Developmental lung diseases

4 Chronic thromboembolic pulmonary hypertension and other pulmonary artery obstructions

- 4.1 Chronic thromboembolic pulmonary hypertension
- 4.2 Other pulmonary artery obstructions
 - 4.2.1 Angiosarcoma
 - 4.2.2 Other intravascular tumours
 - 4.2.3 Arteritis
 - 4.2.4 Congenital pulmonary arteries stenoses
 - 4.2.5 Parasites (hydatidosis)

5 Pulmonary hypertension with unclear and/or multifactorial mechanisms

- 5.1 Haematological disorders: chronic haemolytic anaemia, myeloproliferative disorders, splenectomy
- 5.2 Systemic disorders, sarcoidosis, pulmonary histiocytosis, lymphangioleiomyomatosis, neurofibromatosis
- 5.3 Metabolic disorders: glycogen storage disease, Gaucher disease, thyroid disorders
- 5.4 Others: pulmonary tumoral thrombotic microangiopathy, fibrosing mediastinitis, chronic renal failure (with/without dialysis), segmental pulmonary hypertension

BMPR2: bone morphogenetic protein receptor type 2; *EIF2AK4*: eukaryotic translation initiation factor 2 alpha kinase 4. Reproduced from [1] with permission from the publisher.

the majority of patients diagnosed with PCH. These findings suggest that, in most cases, PCH represents a secondary angioproliferative process caused by post-capillary obstruction.

Although post-capillary and capillary remodelling is usually more conspicuous, pulmonary arterial lesions are also encountered in PVOD. Arterial lesions in PVOD resemble that of PAH with eccentric intimal fibrosis and medial hypertrophy (figure 1). However, plexiform (or complex) lesions characteristic of severe PAH are not present. Thrombotic occlusion can complicate vascular lesions and subsequent recanalisation

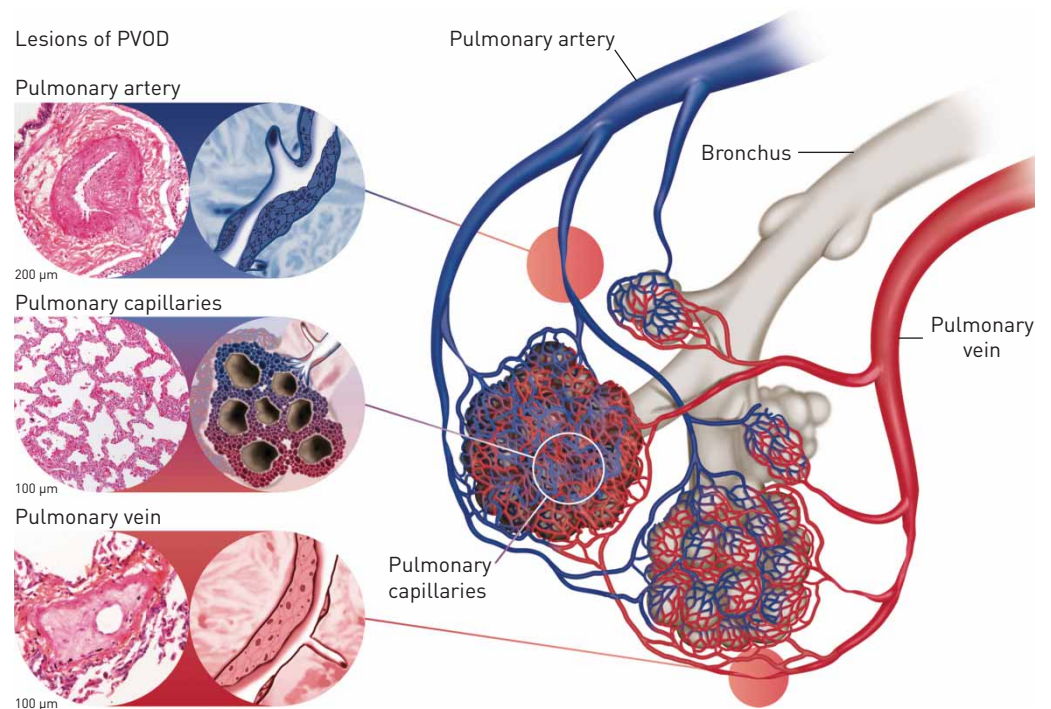

FIGURE 1 Vascular lesions and pathological features of pulmonary veno-occlusive disease (PVOD). All three compartments of the pulmonary microcirculation are affected in PVOD, although there is a preferential involvement of the pulmonary venous system. Venular lesions include intimal fibrosis of small pre-septal venules. Capillary lesions are characterised by exuberant proliferation of endothelial cells (capillary haemangiomas). Arterial lesions resemble those of pulmonary arterial hypertension with intimal fibrosis and medial hypertrophy, but complex plexiform lesions are absent.

may produce “colander-like” lesions. Occult pulmonary haemorrhage occurs frequently in PVOD, probably due to post-capillary obstruction [19]. Large amounts of haemosiderin are found in alveolar macrophages and type 2 pneumocytes as well as deposits in the interstitium. Oedema is also present in the interstitium and is most prominent along the interlobular septae, which may eventually progress to fibrosis.

In an explanatory approach, different forms of chronic pulmonary vascular diseases such as PAH, PVOD or chronic thromboembolic PH have traditionally been labelled by their anatomical site of predilection, *e.g.* muscular pulmonary arteries, pulmonary venules or larger elastic type arteries. However, recent pathological studies have led to the increasing recognition of an apparent overlap between arterial and venous diseases [20]. DORFMÜLLER *et al.* [21] showed that 75% of patients with connective tissue disease-associated PAH display significant obstructive venous lesions. This finding may explain, in part, the clinical observation of poor response to PAH therapy in some patients with systemic sclerosis-associated PAH. Intriguingly, a recent study by the same authors has shown that conspicuous remodelling of pre-septal venules, septal veins and systemic lung vessels are also present in patients with chronic thromboembolic PH, suggesting that post-capillary remodelling may be related to the increase in patent bronchopulmonary venous anastomoses [22].

Genetics of PVOD

In 2014, the French PH network reported the genealogy of 13 PVOD families with heritable disease [8]. With careful inspection of the genealogy of these 13 families, we were struck by the fact that only one generation was affected by the disease and a high frequency of consanguinity was encountered, which was present in more than half of the families (figure 2). Both of these observations are characteristic of autosomal recessive transmission. Whole-exome sequencing on two affected siblings from five families allowed the demonstration that biallelic mutations in *EIF2AK4* were present in all 13 PVOD families. Interestingly, one of the 13 families carrying *EIF2AK4* mutations was initially diagnosed with PCH [8]. Subsequently, BEST *et al.* [14] also identified *EIF2AK4* mutations in another PCH family and in sporadic PCH cases. More recently, large gypsy families from Spain have been described with several cases of PVOD due to bi-allelic *EIF2AK4* mutation [23]. Paediatric cases of PVOD associated with biallelic mutations of *EIF2AK4* have been also reported and, to date, the youngest patient diagnosed with heritable PVOD was 11 years old [8, 14, 23].

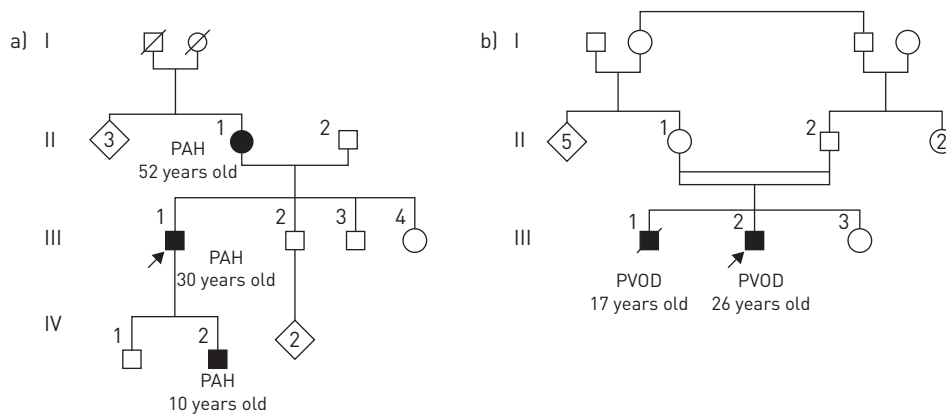

FIGURE 2 Illustrative family trees of heritable pulmonary arterial hypertension [PAH] and pulmonary veno-occlusive disease [PVOD]. a) Heritable PAH due to a *BMPR2* [bone morphogenetic protein receptor type 2] mutation and b) heritable PVOD due to biallelic mutations in the *EIF2AK4* [eukaryotic translation initiation factor 2 alpha kinase 4] gene. Heritable PAH is transmitted as an autosomal dominant trait with incomplete penetrance; each generation could be affected by the disease. Heritable PVOD is transmitted as an autosomal recessive trait; only one generation is affected by the disease and consanguinity is often reported.

In the French PH network, genetic counselling and *EIF2AK4* mutation screening have been offered to all patients with confirmed or suspected PVOD, with or without a family history of the disease [24]. Although biallelic *EIF2AK4* mutations had been found in all familial cases of PVOD, mutations were also identified in 9% (7 out of 81) of apparently sporadic cases of PVOD. *EIF2AK4* mutation carriers are characterised by a young age at diagnosis and the absence of risk factors for PVOD, such as exposure to alkylating agents or organic solvents (see later in this review). To date, the penetrance of PVOD in carriers of biallelic *EIF2AK4* mutations appears high, but the exact rate of penetrance remains to be determined.

Finally, the discovery of *EIF2AK4* mutation confirmed that PVOD and PCH are two clinico-pathological presentations of the same disease entity. All patients carrying biallelic mutations in the *EIF2AK4* gene are grouped under the term “heritable”, group 1'.2 in the current classification of PH (table 1). Although mutations in the bone morphogenetic receptor type 2 (*BMPR2*) gene have been reported in familial forms of suspected PVOD [25], these cases of PVOD associated with *BMPR2* mutations raise the question of possible misclassification of these patients.

Risk factors and associated conditions in PVOD

Chemotherapy

Numerous case reports have reported a temporal association between administration of chemotherapeutic agents and the development of PVOD [26–35]. Hepatic veno-occlusive disease (or sinusoidal obstruction syndrome) is an uncommon but well-recognised complication of high-dose chemotherapy, particularly in the setting of haematopoietic stem cell transplantation [36, 37]. RANCHOUX *et al.* [38] recently performed a systematic analysis of possible cases of chemotherapy-induced PVOD from the French PH network and concluded that alkylating agents represented the predominant drug class associated with chemotherapy-induced PVOD. Unfortunately, most of the patients received a regimen of chemotherapy that included several concomitant or sequential drugs, resulting in difficulties in identifying specific drugs that were associated with PVOD. The French PH network have also recently reported on cases of PVOD in patients receiving mitomycin-C alone or in association with 5-fluorouracil for the treatment of squamous anal cancer [39]. Using data from cancer registries in France, the estimated incidence of PVOD in patients with anal cancer was 3.9 per 1000 patients per year, markedly higher than the incidence rate of 0.5 per million persons per year for idiopathic PVOD [39]. Chemotherapy-induced PVOD has been reported in the setting of paediatric cancer and haematological malignancies, particularly after bone marrow transplantation [30, 40]. Radiotherapy has been suggested as a risk factor for PVOD, but data are lacking. Of note, the identification of alkylating agents as a risk factor for PVOD has allowed the development of novel animal models of PVOD (see later).

Organic solvent exposure

Occupational exposure is emerging to be a potentially relevant and frequently encountered risk factor for PVOD. In a recent case-control study comparing PVOD patients with PAH [41], PVOD was linked to occupational exposure to organic solvents, with trichloroethylene (a chlorinated solvent) being the main agent implicated in this association. A history of significant trichloroethylene exposure was found in 42% of PVOD patients *versus* only 3% of PAH (adjusted OR 8.2, 95% CI 1.4–49.4). PVOD patients with a

positive exposure history were characterised by older age of disease onset and the absence of mutations for the *EIF2AK4* gene, whereas those without an exposure history were typically younger and a significant proportion harboured biallelic *EIF2AK4* mutations [41].

Tobacco exposure

Cumulative tobacco exposure has been reported to be higher in PVOD compared with idiopathic PAH, a finding that is independent of gender [25]. In the recent study demonstrating the role of organic solvent in the development of PVOD, it is important to note that all patients with significant exposure to trichloroethylene had concurrent tobacco exposure (mean total exposure of 38 pack-years) [41]. This could suggest a potentiator effect of tobacco and solvent exposures for the development of PVOD. Interestingly, a higher frequency of tobacco exposure has also been found in patients with PAH compared with healthy controls or chronic thromboembolic PH patients [42]. It is well known that tobacco exposure can result in endothelial dysfunction [43] and can directly induce pulmonary vascular remodelling in animal models of PH [44, 45]. However, it remains undetermined why tobacco exposure appears to be more strongly associated with PVOD, which has a predilection for affecting the pulmonary venous and capillary compartments.

Autoimmunity and inflammatory conditions

It is increasingly recognised that significant venular involvement may be a relatively common occurrence in connective tissue disease-associated PAH, particularly systemic sclerosis [21, 46, 47]. PVOD has also been reported to be associated with other inflammatory disorders such as sarcoidosis [48], Langerhans' cell granulomatosis [49] and Hashimoto's thyroiditis [50], although these associations are restricted to isolated case reports or small series. The true prevalence of PVOD in connective tissue disease-associated PAH is unknown, as sufficiently large histological series are unavailable for systematic evaluation. However, a recent study suggested that as many as two-thirds of patients with precapillary PH due to systemic sclerosis may display radiological signs of PVOD on high-resolution computed tomography (HRCT) of the chest [51], consistent with the estimation of proportion of significant venous involvement in histological series of connective tissue disease-associated PAH [21].

Molecular pathogenesis and animal models of PVOD

In contrast to PAH, little is currently known regarding the pathobiology of PVOD. However, PVOD and PAH display some overlapping clinical and histological features, and it is likely that they share certain convergent molecular pathways. Indeed, both conditions are characterised by over-activation of the platelet-derived growth factor/platelet-derived growth factor receptor axis [52–55] and serotonin-induced smooth muscle hyperplasia is a common pathogenic mechanism seen in various forms of PH [56]. In both PVOD and PAH, endothelial proliferation is a feature of vascular lesions and proangiogenic factors producing c-kit⁺ mast cells also infiltrate vascular lesions [53, 54, 57]. Although controversial, another common molecular pathomechanism between PAH and PVOD may be the decreased production of nitric oxide (NO) by the pulmonary endothelium. Indeed, endothelial NO synthase is specifically reduced in PVOD when pulmonary arterial hypertensive remodelling is concomitantly present [58]. However, in contrast to plexiform lesions of idiopathic PAH, vascular lesions of PVOD retain markers of cell growth suppression such as peroxisome proliferation-activated receptor- γ and caveolin-1. This suggests that the atypical endothelial cell phenotypes that lead to PVOD and idiopathic PAH are distinct [59].

Immune-mediated injury of pulmonary venules has been proposed as a potential mechanism and inflammatory conditions are known to be associated with PVOD. Cytotoxic T-cell, natural killer cell and natural killer T-cell functions may play a critical role in vascular homeostasis. The analysis of the cytolytic compartment of inflammatory cells showed significant modifications in the proportions of circulating cytotoxic T-cell, natural killer cell and natural killer T-cell populations in PVOD and not in PAH, and this is associated with wasting of their granulysin content in PVOD [60]. This may explain the rise in the granulysin serum concentration in PVOD as compared with PAH patients. Granulysin is implicated in a myriad of diseases including infection, cancer, autoimmunity, skin and reproductive diseases [61], and its deregulation in PVOD may also be of importance in the pathogenesis of the disease.

The discovery of biallelic mutations in the *EIF2AK4* gene as the cause of heritable PVOD has created opportunities to elucidate the central molecular pathways involved in PVOD pathogenesis, akin to our understanding of the central role of the *BMPR2*/transforming growth factor- β axis in PAH following the discovery of *BMPR2* mutations. The *EIF2AK4* gene codes for general control nonderepressible 2 (GCN2), which belongs to a family of four kinases that phosphorylate the α -subunit of eukaryotic translation initiation factor 2 (eIF2 α) (figure 3). These four serine/threonine kinases, GCN2, PERK (PKR-like endoplasmic reticulum kinase), PKR (protein kinase double-stranded RNA-dependent) and HRI (heme-regulated inhibitor), are involved in control of general translation in response to various cellular stresses. Phosphorylation of eIF2 α protects cells by reducing protein synthesis and regulating changes in

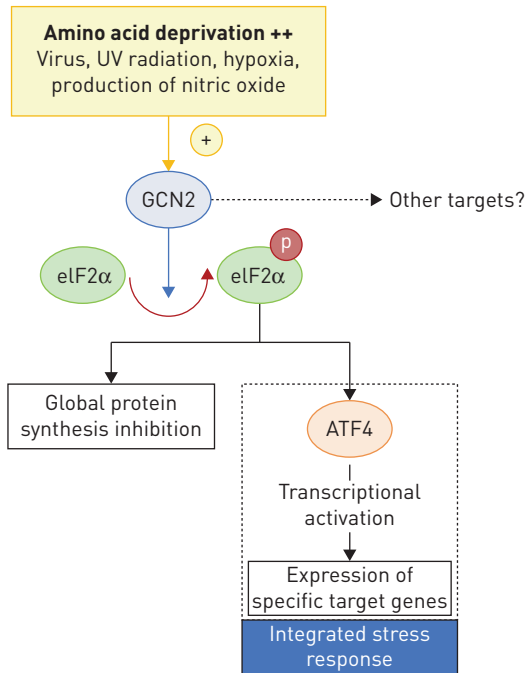

FIGURE 3 GCN2 [general control nonderepressible 2] pathway. Heritable pulmonary veno-occlusive disease (PVOD) is due to biallelic mutations of the *EIF2AK4* (eukaryotic translation initiation factor 2 alpha kinase 4) gene coding for GCN2. GCN2 belongs to a family of four kinases and phosphorylates the α -subunit of eukaryotic translation initiation factor 2 (eIF2 α), which is involved in control of general translation in response to various cellular stresses (via activating transcription factor [ATF]4). The main trigger for GCN2 activation is amino acid deprivation (++), but it has been demonstrated that GCN2 may be involved in response to other triggers, such as viral infections, hypoxia, production of nitric oxide (decreased arginine) or ultraviolet (UV) radiation. Phosphorylation of eIF2 α protects cells by reducing protein synthesis and regulating changes in expression of genes involved in stress responses [resistance to oxidative stress, inflammation, cell survival or angiogenesis], defined as the “integrated stress response”. The link between *EIF2AK4* mutations, GCN2 expression and the development of venular and capillary lesions in human PVOD remains elusive.

expression of genes involved in stress responses, defined as the “integrated stress response” [62, 63]. These genes are involved in a variety of cellular mechanisms, such as resistance to oxidative stress, inflammation, cell survival or angiogenesis. In particular, GCN2 is known to induce changes in gene expression in response to amino acid deprivation (figure 3) [8, 62, 63]. GCN2 has been demonstrated to be involved in responses to other triggers, including viral infections, hypoxia or ultraviolet radiation [63]. To date, eIF2 α is the only characterised substrate of GCN2, but there is evidence that the effects of activation of GCN2 could occur without changes in eIF2 α phosphorylation, suggesting other pathways may be controlled by GCN2. The role and expression of GCN2 in the pulmonary vasculature is largely unknown; however, one can hypothesise that a reduction of GCN2 activity due to *EIF2AK4* mutations may lead to an increase in vulnerability to oxidative stress and an increase in inflammation [64]. Regarding the venular and capillary toxicity of alkylating agents, it is of interest to note that in animal models (*Gcn2*^{-/-} mice), a loss of GCN2 promotes oxidative stress and inflammation-mediated DNA damage during asparaginase therapy, suggesting that GCN2 protects against hepatotoxicity during asparaginase treatment [64]. Hence, further investigations will be needed to understand the link between *EIF2AK4* mutations, GCN2 expression and the development of venular and capillary lesions in human PVOD.

Recently, LATHEN *et al.* [65] demonstrated that the ERG–apelin receptor (APLNR) axis may play a role in the control of pulmonary venule endothelial proliferation. ERG is a member of the Ets family of transcription factors and has been identified as a modulator of endothelial cell differentiation. These authors demonstrated that ERG binds to and serves as a transcriptional activator of the G-protein-coupled receptor gene, *APLNR*, and that knockout of either *ERG* or *APLNR* results in pulmonary venous specific endothelial proliferation *in vitro*. Mice with homozygous deletion of *ERG* or *APLNR* develop remodelled post-capillary pulmonary venules. In human PVOD lung tissue, levels of ERG protein and *APLNR* mRNA and protein were significantly decreased compared with control lungs. However, the authors did not find any difference in the expression of GCN2 in lung tissues from animals with homozygous or heterozygous deletion of *ERG* or *APLNR*. Hence, the relationship between *EIF2AK4* and the ERG–APLNR axis should be better characterised to understand the pathobiology of PVOD.

With the identification of alkylating agents as a risk factor for the development of PVOD [38], animal models of chemotherapy-induced PH have been explored. In experimental models, cyclophosphamide exposure was able to induce PH in three different animal species: mouse, rat and rabbit [38]. In rats, intraperitoneal injection of mitomycin-C resulted in the development of PVOD, as demonstrated by the presence of PH at right heart catheterisation and preferential remodelling of small pulmonary veins together with foci of intense endothelial cell proliferation of the capillary bed [39]. Importantly, mitomycin-C administration resulted in a dose-dependent depletion of lung GCN2 protein levels whereas lung BMPR2 levels were unaffected in these animals. Animal models will provide an opportunity to gain further insights into the molecular mechanism of PVOD and the exploration of novel therapeutic targets.

Epidemiology

Prevalence and incidence rates of PVOD can only be estimated since accurate diagnosis is challenging without histological (or genetic) confirmation and many cases of PVOD remain misclassified as PAH. Histopathological series of patients with hypertensive pulmonary vascular disease suggest that PVOD accounts for perhaps 3–12% of cases labelled as “idiopathic PAH” *ante-mortem* [66–68]. The representation of PVOD might be even higher if patients with “treatment refractory PAH” who require lung transplantation are considered [69]. Thus, a conservative estimate is a prevalence of ~1–2 cases per million inhabitants with an annual incidence rate of ~0.1–0.5 per million for idiopathic or heritable PVOD. However, this figure does not account for PVOD in the setting of connective tissue disease or other associated conditions/risk factors (chemotherapy, solvents), suggesting that the true number of PVOD cases is likely to be higher.

PVOD has been reported to occur across all age groups from paediatric to elderly populations [3, 19, 25]. Discovery of biallelic mutations of the *EIF2AK4* gene in 13 families from the French PH network suggests that heritable PVOD patients are young at diagnosis (27 ± 10 years) [8]. As suspected with autosomal recessive transmission, the sex ratio in heritable PVOD is equally distributed [25, 70], which is in contrast to the female predominance found in PAH [71, 72]. Sporadic PVOD cases are predominantly male with an older age at diagnosis [41].

Diagnosis of PVOD

Clinical features

PVOD and PAH share a common clinical presentation and are characterised by insidious onset of fatigue and breathlessness progressing to symptoms of right heart failure in end-stage disease. Similar to PAH, diagnosis is often delayed and most patients are in New York Heart Association functional class III or IV by the time of formal diagnosis [25, 73, 74]. Typical clinical signs of PH are found with right ventricular heave, a loud pulmonary component of the second heart sound and a systolic murmur of tricuspid regurgitation together with signs of overt right heart failure in decompensated disease. Auscultatory crackles over the lung fields and pleural effusions may be present but these features are rare apart from the situation of pulmonary oedema complicating pulmonary vasodilator therapy. The development of pulmonary oedema following vasodilator therapy strongly supports the diagnosis of PVOD. Despite the presence of alveolar haemorrhage on histological examination and bronchoalveolar lavage (BAL), clinically apparent haemoptysis is not more common than what is observed in PAH [25]. Clubbing and Raynaud’s phenomenon are reported to occur in both PVOD and PAH in a comparable proportion [25].

Doppler echocardiography

Transthoracic echocardiography remains the most widely used technique for the detection of PH [75]. No specific features of PVOD are found on echocardiographic examination, and findings reflect the presence of precapillary PH with elevated tricuspid regurgitation velocity with or without right-sided chamber dysfunction depending on disease severity. Echocardiography may be useful to exclude left-sided cardiac disease as a cause of pulmonary oedema.

Invasive haemodynamic evaluation by right heart catheterisation

Pulmonary haemodynamics in PVOD are indistinguishable from other forms of precapillary PH and are characterised by an mPAP ≥ 25 mmHg, normal pulmonary artery wedge pressure (PAWP) ≤ 15 mmHg and elevated pulmonary vascular resistance. Although the main anatomical site of disease in PVOD resides in the post-capillary venules, PAWP is usually normal [7, 25, 70]. In a large series where patients with histologically proven PVOD and idiopathic PAH were compared, pulmonary haemodynamics at diagnosis were similar in the two groups [25].

When PAWP is obtained during balloon occlusion, flow is terminated distal to the occluded pulmonary artery branch, producing a static column of blood that reflects the pressure in a pulmonary vein of a similar diameter to that of the occluded artery branch. In other words, PAWP is a measure of the pressure in a relatively large calibre pulmonary vein, which is not affected by the disease (figure 4) [76]. In PVOD,

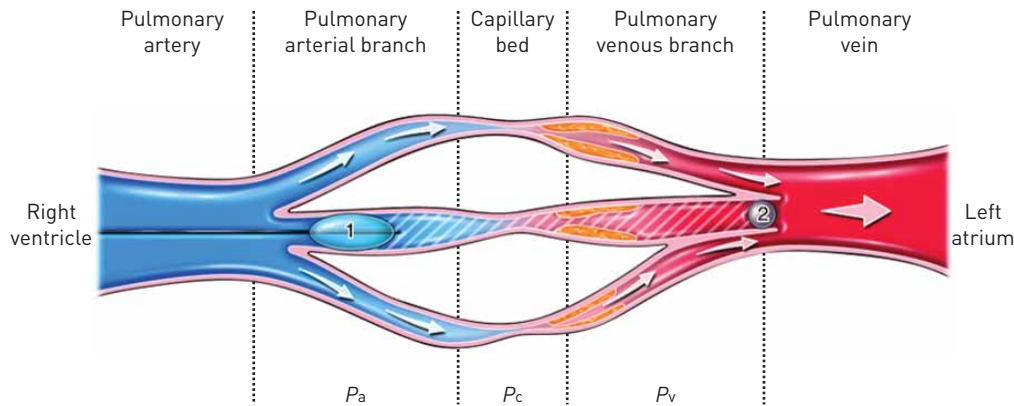

FIGURE 4 Normal pulmonary artery wedge pressure in pulmonary veno-occlusive disease (PVOD). In PVOD, the small pulmonary veins are affected, leading to an elevation of pressure in this region (P_v), as well as to an elevation in true pulmonary capillary pressure (P_c) and pre-capillary pulmonary arterial pressure (P_a). Larger pulmonary veins are usually not affected by PVOD, and it is in fact the pressure here that is reflected by pulmonary artery wedge pressure; the static column of blood (hatched) occluded by pulmonary arterial catheter wedging or balloon inflation of a pulmonary arterial branch (balloon 1) reflects the pressure in a vein of similar diameter (balloon 2), usually of a larger size than those vessels affected by PVOD. Therefore, this measurement technique does not reflect the important elevation of pressure in the smaller diameter vessels associated with PVOD.

PAWP is not a reflection of the true pulmonary capillary pressure, which is elevated in PVOD due to downstream obstruction of pulmonary venules. Elevation of pulmonary capillary pressure explains the occurrence of pulmonary oedema in PVOD, which may be precipitated by the administration of pulmonary vasodilators resulting in preferential dilatation of pulmonary arterioles and flooding of pulmonary capillaries. In clinical practice, direct measurement of pulmonary capillary pressure is not possible although analysis of the pulmonary artery pressure decay curve following balloon occlusion has been proposed as a theoretical method for estimating pulmonary capillary pressure, allowing partitioning of vascular resistance into arterial and capillary-venous components [77, 78]. However, limited studies have not demonstrated the clinical utility of this technique for the differential diagnosis of PVOD [79, 80].

In idiopathic PAH, performing an acute vasodilator challenge is mandatory in order to identify a subset of patients (<10%) who will test positive and demonstrate a long-term response to calcium channel blockers [81, 82]. Furthermore, acute responders in idiopathic PAH have a substantially improved prognosis compared with nonresponders [83]. As proposed by the ESC/ERS guidelines [1], a positive acute vasodilator response (inhaled nitric oxide, intravenous epoprostenol and *i.v.* adenosine) is defined as a ≥ 10 mmHg fall in mPAP to an absolute level of ≤ 40 mmHg accompanied by an unaltered or improved cardiac output.

The development of pulmonary oedema during acute vasodilator testing has been reported in PVOD [70, 84]. A series of 24 patients with histologically confirmed PVOD did not report any occurrence of pulmonary oedema when inhaled NO (10 ppm) was used for acute vasodilator testing and given briefly for 5–10 min [25]. Thus, very short-term administration of inhaled NO appears to be safe in PVOD. However, the absence of pulmonary oedema during acute testing does not provide any predictive information on those who will subsequently develop pulmonary oedema following initiation of targeted PAH therapy [25]. In a previous study, we reported a positive response of 12.2% in 41 PVOD patients but none of them presented with a long-term response to calcium channel blockers [81]. Importantly, PVOD patients who respond acutely to inhaled NO may develop severe pulmonary oedema rapidly after initiation of calcium channel blocker therapy [25, 81]. Given the above considerations, acute vasoreactivity testing is not routinely required in PVOD [1].

Radiographic findings

Plain radiography usually offers limited help in the differential diagnosis of PVOD unless overt pulmonary oedema is present [25, 70]. Instead, HRCT of the chest has become the mainstay imaging modality to assist with the noninvasive diagnosis PVOD. A triad of characteristic HRCT features has been described in PVOD [12, 13, 85, 86], these include: 1) mediastinal lymph node enlargement; 2) centrilobular ground-glass opacities; and 3) smooth thickening of the interlobular septa (figure 5). Data from patients with histologically proven PVOD confirmed the diagnostic utility of HRCT and demonstrated that 75% of these patients have at least two of the abovementioned HRCT abnormalities [25]. However, the corollary is that the absence or the presence of only one HRCT sign does not completely rule out the possibility of PVOD.

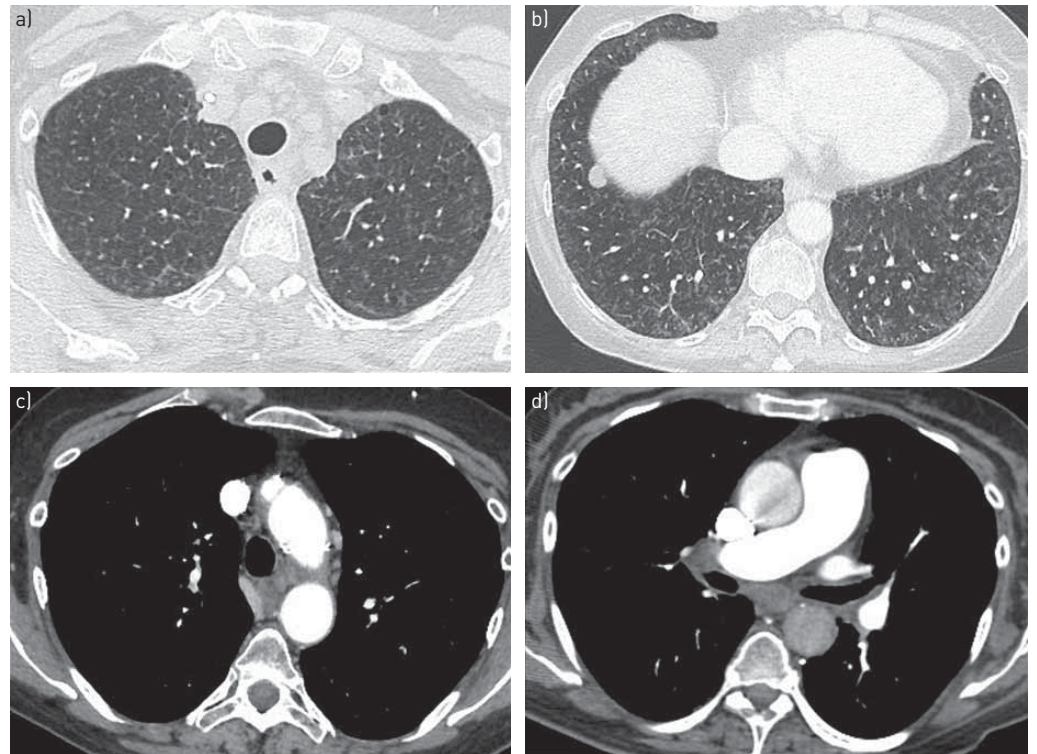

FIGURE 5 High resolution computed tomography features of pulmonary veno-occlusive disease. a, b) Presence of septal lines and centrilobular ground-glass opacities. c, d) latero-aortic and subcarinal lymph node enlargement.

GÜNTHER *et al.* [51] documented that 61.5% of patients with systemic sclerosis-associated precapillary PH have at least two characteristic signs of PVOD on HRCT. Notably, those with at least two PVOD signs were associated with a high risk of pulmonary oedema following PAH therapy (eight out of 16 patients) and more rapid progression to death or lung transplantation. The important prognostic and management implications of these findings require further confirmation in larger cohorts of systemic sclerosis patients. Nevertheless, both histological and radiological studies support the assertion that venous involvement in systemic sclerosis-associated precapillary PH is a common occurrence.

Ventilation/perfusion lung scan

A ventilation/perfusion (V'/Q') lung scan is recommended by guidelines as a routine investigation in the diagnostic work-up of PH in order to detect chronic thromboembolic disease, which is characterised by the presence of unmatched perfusion defects [1]. Although it has been suggested that unmatched perfusion defects may also be found in PVOD [3], a recent study demonstrated that the vast majority of V'/Q' lung scans in patients with PVOD are in fact normal [87]. Small non-matched defects were infrequently seen in PVOD patients (7.1%) and occurred at similar rates to idiopathic PAH (10%). Therefore, a V'/Q' lung scan should not be considered as a useful test for discriminating PVOD from PAH.

Lung function, gas exchange and exercise testing

Despite the presence of parenchymal abnormalities on HRCT, spirometry and lung volumes are typically preserved in PVOD [25]. Severe reduction in the diffusing capacity of the lung for carbon monoxide ($DLCO$) to less than 50% of the predicted value is common in PVOD [25], in contrast with idiopathic or heritable PAH where $DLCO$ is relatively preserved for a long time [88]. The lower $DLCO$ observed in PVOD could be explained by a greater reduction in capillary blood volume from a compromised pulmonary vascular bed and poorer membrane diffusion as a result of interstitial oedema. Arterial blood gas analysis typically reveals major resting hypoxaemia in PVOD compared with idiopathic or heritable PAH. MONTANI *et al.* [25] showed that mean partial pressure of arterial oxygen in PVOD patients averaged 61.3 ± 17.3 mmHg versus 75.4 ± 3.8 mmHg in PAH. Data on 6-min walking distance in PVOD are scarce; however, oxygen desaturation nadir during the 6-min walk test has been shown to be consistently lower in PVOD compared with PAH [19]. Thus, $DLCO$ and arterial oxygenation parameters can be used as ancillary diagnostic tools to assist with discriminating PVOD from idiopathic PAH.

The physiological response during cardiopulmonary exercise testing in PVOD was recently reported by LAVENEZIANA *et al.* [89] in a homogeneous group of heritable PVOD patients harbouring *EIF2AK4* biallelic mutations. Compared with idiopathic PAH, the PVOD group had lower peak oxygen consumption, greater oxygen desaturation during exercise, greater ventilatory inefficiency, higher dead-space ventilation at peak exercise and greater dyspnoea intensity as measured by the Borg score. PAH and PVOD patients were well matched in terms of baseline anthropometric measurements, lung function and resting haemodynamics. Thus, at similar levels of haemodynamic derangement, PVOD patients have heightened sensation of dyspnoea, worse aerobic exercise capacity and greater gas exchange abnormalities.

Bronchoalveolar lavage

Due to the presence of post-capillary block, occult alveolar haemorrhage is a common histological finding in PVOD. RABILLER *et al.* [19] found that haemosiderin-laden macrophages were significantly increased in the BAL fluid of PVOD patients resulting in high Golde scores. Although not routinely performed in the diagnostic work-up of PH, bronchoscopy with BAL can be a useful investigation in patients with suspected PVOD, unless severe hypoxaemia is present rendering the procedure unsafe. Similar to chest HRCT features of PVOD, the absence of alveolar haemorrhage does not exclude a diagnosis of PVOD. Transbronchial biopsy should never be performed in patients with severe PH due to the unacceptably high risk of life-threatening bleeding. Finally, a recent preliminary study suggested that an increased number of haemosiderin-laden macrophages could also be detected in sputum specimens of PVOD patients [90]. The clinical utility of sputum examination as a noninvasive tool in the work-up of PVOD warrants further study.

The noninvasive diagnostic approach

Although histology remains the gold standard for a definitive diagnosis of PVOD, lung biopsy is contraindicated in the setting of clinically important PH [1]. Because histological confirmation may only be performed on *post-mortem* or explanted lung specimens, a noninvasive diagnostic approach is required. At the French Referral Centre, we have been using a noninvasive diagnostic strategy based on clinical features and results obtained from a battery of investigations (table 2). As detailed above, a number of salient features can help distinguish PVOD from PAH: the combination of very low *DLCO*, resting hypoxaemia, severe desaturation on exercise, two or more characteristic radiological signs on chest HRCT and occult alveolar haemorrhage on BAL can all be used to support a diagnosis of PVOD. Finally, genetic analysis could identify heritable PVOD in the presence of *EIF2AK4* biallelic mutations. Due to the autosomal recessive transmission of heritable PVOD, consanguinity and a family history of PH in only one generation should raise the suspicion of heritable PVOD.

Natural history and prognosis of PVOD

Data on the natural history of PVOD are limited, but the disease is usually characterised by inexorable progression. Prognosis is considered to be dismal and significantly worse than other forms PAH. Survival data has been reported in two case series in the literature. In a series of 11 PVOD patients, HOLCOMB *et al.* [70] reported a mortality rate of 72% within 1 year of diagnosis. A more recent and larger series by our group found that the mean time from diagnosis to death or lung transplantation was 11.8 months, and the mean time from the first reported symptom to death or lung transplantation was 24.4 months [25]. The rapid and progressive course of PVOD requires the clinician to have a high index of suspicion in order to achieve timely diagnosis and early referral for lung transplantation.

Therapeutic options in PVOD

The past decade has witnessed a tremendous expansion of pharmacotherapeutic options for patients with PAH. Advanced therapy with “targeted PAH” drugs such as prostanoids, endothelin-1 receptor antagonists, phosphodiesterase type 5 inhibitors and soluble guanylate cyclase stimulators have significantly improved the quality of life and outlook for PAH patients [83, 91]. By contrast, randomised controlled trials are lacking in PVOD and there remains no medical therapy with proven efficacy.

General and supportive measures

Hypoxaemia should be corrected by oxygen administration to prevent further aggravation of PH from hypoxic pulmonary vasoconstriction. No outcome data on anticoagulation in PVOD exists and its use has been extrapolated from recommendations made for PAH [92]. Similar to PAH, *in situ* thromboses of the pulmonary microcirculation are observed in PVOD [4], supporting the biological rationale of anticoagulation. However, occult pulmonary haemorrhage is also a common finding in PVOD and anticoagulation should not be given to patients with a history of haemoptysis. Recent ESC/ERS guidelines concluded that evidence of oral anticoagulation is confined to patients with idiopathic PAH, heritable PAH and PAH due to anorexigens. No recommendation of anticoagulation has been proposed for PVOD [1].

TABLE 2 Comparison of key distinguishing features between pulmonary arterial hypertension (PAH) and pulmonary veno-occlusive disease (PVOD)

	PAH	PVOD
Genetics		
Main gene mutation	<i>BMPR2, ACVRL1, ENG, KCNK3, CAV-1, SMAD9</i>	<i>EIF2AK4</i>
Genetic transmission	Autosomal dominant	Autosomal recessive
Epidemiology		
Estimated prevalence	15 cases per million	1–2 cases per million
Sex ratio	Female predominance (~2:1)	No sex predominance
Smoking	Possible association	More prevalent than idiopathic PAH
Occupational exposure	Absent	Organic solvent (trichloroethylene)
Risk factors		
Drugs and toxins	Anorexigens (aminorex, fenfluramine derivatives, benfluorex), dasatanib, interferon	Chemotherapy (alkylating agents)
Associated conditions	Connective tissue disease, congenital heart disease, HIV infection, portal hypertension	Connective tissue disease particularly in systemic sclerosis
Clinical examination		
Haemoptysis	Possible	Possible
Auscultatory crackles	Absent	Rare, except in presence of pulmonary oedema
Pleural effusions	Possible	Possible
Right heart catheterisation		
mPAP, PAWP, PVR	Increased mPAP, normal PAWP, increased PVR	Increased mPAP, normal PAWP, increased PVR
Acute vasoreactivity testing	~10% in idiopathic PAH (predicts long-term CCB response)	~10% (not a predictor of CCB response)
Pulmonary function		
FEV ₁ , FVC, TLC	Normal (possible mild reduction)	Normal (possible mild reduction)
D _{LCO} , D _{LCO} /V _A	Normal or mildly reduced	Severe reduction
Resting P _{aO₂}	Normal or mildly reduced	Often severe reduction
Desaturation on exercise	Often present	Often severe reduction
Imaging		
Chest HRCT	Usually normal parenchyma	Centrilobular ground-glass opacities, septal lines, mediastinal lymph node enlargement
V/Q' lung scan	Usually normal	Usually normal
Bronchoscopy		
BAL	Normal	Possible occult alveolar haemorrhage
Treatment		
Targeted PAH therapy	RCTs demonstrating improved haemodynamics, functional capacity and clinical outcomes	Risk of pulmonary oedema Conflicting data from small case series

mPAP: mean pulmonary artery pressure; PAWP: pulmonary artery wedge pressure; PVR: pulmonary vascular resistance; FEV₁: forced expiratory volume in 1 s; FVC: forced vital capacity; TLC: total lung capacity; D_{LCO}: diffusing capacity of the lung for carbon monoxide; D_{LCO}/V_A: D_{LCO} adjusted for alveolar volume; P_{aO₂}: arterial oxygen tension; HRCT: high-resolution computed tomography; V/Q': ventilation/perfusion; BAL: bronchoalveolar lavage; *BMPR2*: bone morphogenetic protein receptor type 2; *ACVRL1*: activin A receptor type II-like kinase 1; *ENG*: endoglin; *KCNK3*: potassium channel subfamily K member 3; *CAV-1*: caveolin 1; *EIF2AK4*: eukaryotic translation initiation factor 2 alpha kinase 4; CCB: calcium channel blocker; RCT: randomised controlled trial.

Targeted PAH therapy

Regulatory authorities worldwide have now approved numerous drugs for treatment of PAH. Currently approved PAH drugs target one of the three major pathways involved in PAH pathogenesis: the prostacyclin, endothelin-1 and NO pathways (table 3) [83]. All PAH drugs have vasodilatory properties and also variable antiproliferative effects on the pulmonary vasculature [93]. However, data on the use of PAH therapy in PVOD are weak and conflicting. Case reports/series and anecdotal experience suggests that some PVOD patients may derive haemodynamic and functional improvements with PAH therapy, or at least a stabilisation of the disease course [70, 94–104]. However, a long-term clinical response is rarely witnessed.

PAH therapies must be used with great caution in patients with PVOD and treatment should only be conducted in expert pulmonary vascular centres with experience in the management of this condition. Life-threatening pulmonary oedema is the feared complication of pulmonary vasodilatory therapy in PVOD, and can occur with any class of PAH drug [2]. Prevalence of pulmonary oedema following initiation of

TABLE 3 Approved pulmonary arterial hypertension therapies

Therapeutic target	Agents approved for clinical use in pulmonary arterial hypertension
Prostacyclin pathway	Prostanoids Epoprostenol (intravenous) Treprostinil (subcutaneous and oral) Iloprost (inhaled) Selective IP prostacyclin receptor agonist Selexipag (oral)
Endothelin-1 pathway	Dual endothelin receptor antagonists Bosentan (oral) Macitentan (oral) Selective endothelin type A receptor antagonists Ambrisentan (oral)
Nitric oxide pathway	Phosphodiesterase type 5 inhibitors Sildenafil (oral) Tadalafil (oral) Soluble guanylate cyclase stimulator Riociguat (oral)

pulmonary vasodilators may be as high as 75% for calcium channel blockers [70] and up to 50% with targeted PAH drugs [25, 51].

The largest published experience of PAH therapy in PVOD is with the use of *i.v.* epoprostenol in 12 patients with severe PVOD as a bridge to transplantation [97]. Epoprostenol was given at low dose ranges (median peak dose of $13 \text{ ng}\cdot\text{kg}^{-1}\cdot\text{min}^{-1}$) with slow up-titration of the dose. All patients receiving epoprostenol were also concurrently listed for transplantation. High-dose loop diuretics are required to minimise the risk of pulmonary oedema. Moderate clinical and haemodynamic improvement may be observed after 3–4 months, but without long-term sustained effects. Mild clinical improvement or stabilisation of disease has also been reported with other PAH drugs such as bosentan [101–103], sildenafil [99, 100, 104] and iloprost [98].

With multiple drug classes now available to treat PAH, sequential combination therapy using a goal-oriented approach has become the standard of care for PAH [83, 105]. Increasingly, upfront combination therapy is also adopted for PAH patients, particularly if high-risk features are present [106–108]. We have reported a case of systemic sclerosis-associated PVOD where sequential combination therapy resulted in severe pulmonary oedema when sildenafil was added due to an inadequate response to bosentan monotherapy [109]. It is our opinion that all patients diagnosed with PAH should be carefully screened for the possibility of PVOD, and careful monitoring must be exercised when PAH therapies are used in cases of suspected PVOD.

Immunosuppressive therapy

The possibility of an underlying inflammatory component in the pathogenesis of PVOD has led to previous anecdotal attempts to employ immunosuppressive therapies such as glucocorticoids, cyclophosphamide and azathioprine [3]. For idiopathic PVOD, few if any reports have described clinical improvement or palliation of symptoms with immunosuppressive therapy. Similarly for patients with PAH, immunosuppression is not recommended by current guidelines [1], although there is renewed enthusiasm to explore novel and more specific targets of immunomodulation in PAH. One exception with the use of immunosuppression in PAH is in the context of systemic lupus erythematosus and mixed connective tissue disease, where glucocorticoids in combination with cyclophosphamide have a possible role and successive outcomes have been reported. In contrast, immunosuppression is not effective for systemic sclerosis-associated PAH. Given the potential harm involved, immunosuppression cannot be recommended at present for cases of idiopathic, heritable or systemic sclerosis-associated PVOD.

Lung transplantation

Lung or heart–lung transplantation remains the only definitive therapy that may offer patients with PVOD the potential for long-term survival. Given that PVOD is rapidly progressive and most patients present with advanced disease, early referral for transplantation should be considered at the time of diagnosis for eligible patients. Bilateral lung transplantation is the most widely used technique worldwide for PVOD, and post-transplant survival appears comparable to that of idiopathic PAH. A recent study reported the evolution of 49 PVOD patients listed for lung transplantation [110]. By 6 months, 22.6% of PVOD patients had been removed from the waiting list due to death, as opposed to 11% of PAH patients. After adjusting

for confounding factors, diagnosis of PVOD was significantly associated with a higher risk of waiting list removal due to death compared with PAH (hazard ratio 2.05; $p < 0.05$) [110]. These results confirmed the poor prognosis of PVOD patients and the importance of referring PVOD patients for lung transplantation early. To date, no histologically proven recurrence of PVOD after lung transplantation has been reported.

Conclusions and future directions

PVOD is an uncommon form of PH, but clinical recognition is crucial due to its dismal prognosis and nonresponsiveness to PAH therapy. Diagnosis remains challenging in clinical practice, but a high degree of diagnostic confidence is possible based on a battery of noninvasive investigations. The discovery of biallelic mutations of the *EIF2AK4* gene in heritable disease will pave the way to allow a better understanding of the molecular pathogenesis of PVOD, akin to the manner in which the discovery of *BMP2* mutation in PAH has led to a major advancement of knowledge. Animal models of PVOD will enable novel therapeutic targets to be tested with eventual translation to human studies. Lung transplantation remains the current therapy of choice for eligible patients with PVOD.

References

- 1 Galie N, Humbert M, Vachiery JL, *et al.* 2015 ESC/ERS Guidelines for the diagnosis and treatment of pulmonary hypertension. *Eur Respir J* 2015; 46: 903–975.
- 2 Montani D, Price LC, Dorfmueller P, *et al.* Pulmonary veno-occlusive disease. *Eur Respir J* 2009; 33: 189–200.
- 3 Mandel J, Mark EJ, Hales CA. Pulmonary veno-occlusive disease. *Am J Respir Crit Care Med* 2000; 162: 1964–1973.
- 4 Pietra GG, Capron F, Stewart S, *et al.* Pathologic assessment of vasculopathies in pulmonary hypertension. *J Am Coll Cardiol* 2004; 43: Suppl., 25S–32S.
- 5 Simonneau G, Gatzoulis MA, Adatia I, *et al.* Updated clinical classification of pulmonary hypertension. *J Am Coll Cardiol* 2013; 62: Suppl., D34–D41.
- 6 Hora J. Zur histologie der klinischen “primären pulmonalsklerose” [On the histology of clinical primary pulmonary sclerosis]. *Frankfurt Z Pathol* 1934; 47: 100–108.
- 7 Heath D, Segel N, Bishop J. Pulmonary veno-occlusive disease. *Circulation* 1966; 34: 242–248.
- 8 Eyries M, Montani D, Girerd B, *et al.* EIF2AK4 mutations cause pulmonary veno-occlusive disease, a recessive form of pulmonary hypertension. *Nat Genet* 2014; 46: 65–69.
- 9 Lau EM, Humbert M. A critical appraisal of the updated 2014 Nice Pulmonary Hypertension Classification System. *Can J Cardiol* 2015; 31: 367–374.
- 10 Lantuejoul S, Sheppard MN, Corrin B, *et al.* Pulmonary veno-occlusive disease and pulmonary capillary hemangiomatosis: a clinicopathologic study of 35 cases. *Am J Surg Pathol* 2006; 30: 850–857.
- 11 Simonneau G, Robbins IM, Beghetti M, *et al.* Updated clinical classification of pulmonary hypertension. *J Am Coll Cardiol* 2009; 54: Suppl., S43–S54.
- 12 Frazier AA, Franks TJ, Mohammed TL, *et al.* From the Archives of the AFIP: pulmonary veno-occlusive disease and pulmonary capillary hemangiomatosis. *Radiographics* 2007; 27: 867–882.
- 13 Resten A, Maitre S, Humbert M, *et al.* Pulmonary hypertension: CT of the chest in pulmonary venoocclusive disease. *AJR Am J Roentgenol* 2004; 183: 65–70.
- 14 Best DH, Sumner KL, Austin ED, *et al.* EIF2AK4 mutations in pulmonary capillary hemangiomatosis. *Chest* 2014; 145: 231–236.
- 15 Huertas A, Girerd B, Dorfmueller P, *et al.* Pulmonary veno-occlusive disease: advances in clinical management and treatments. *Expert Rev Respir Med* 2011; 5: 217–229.
- 16 Montani D, O’Callaghan DS, Savale L, *et al.* Pulmonary veno-occlusive disease: recent progress and current challenges. *Respir Med* 2010; 104: Suppl. 1, S23–S32.
- 17 Wagenvoort CA, Wagenvoort N. The pathology of pulmonary veno-occlusive disease. *Virchows Arch A Pathol Anat Histol* 1974; 364: 69–79.
- 18 Schraufnagel DE, Sekosan M, McGee T, *et al.* Human alveolar capillaries undergo angiogenesis in pulmonary veno-occlusive disease. *Eur Respir J* 1996; 9: 346–350.
- 19 Rabiller A, Jais X, Hamid A, *et al.* Occult alveolar haemorrhage in pulmonary veno-occlusive disease. *Eur Respir J* 2006; 27: 108–113.
- 20 Tudor RM, Archer SL, Dorfmueller P, *et al.* Relevant issues in the pathology and pathobiology of pulmonary hypertension. *J Am Coll Cardiol* 2013; 62: Suppl., D4–D12.
- 21 Dorfmueller P, Humbert M, Perros F, *et al.* Fibrous remodeling of the pulmonary venous system in pulmonary arterial hypertension associated with connective tissue diseases. *Hum Pathol* 2007; 38: 893–902.
- 22 Dorfmueller P, Gunther S, Ghigna MR, *et al.* Microvascular disease in chronic thromboembolic pulmonary hypertension: a role for pulmonary veins and systemic vasculature. *Eur Respir J* 2014; 44: 1275–1288.
- 23 Tenorio J, Navas P, Barrios E, *et al.* A founder EIF2AK4 mutation causes an aggressive form of pulmonary arterial hypertension in Iberian Gypsies. *Clin Genet* 2015; 88: 579–583.
- 24 Girerd B, Montani D, Jais X, *et al.* Genetic counselling in a national referral centre for pulmonary hypertension. *Eur Respir J* 2016; 47: 541–552.
- 25 Montani D, Achouh L, Dorfmueller P, *et al.* Pulmonary veno-occlusive disease: clinical, functional, radiologic, and hemodynamic characteristics and outcome of 24 cases confirmed by histology. *Medicine (Baltimore)* 2008; 87: 220–233.
- 26 Williams LM, Fussell S, Veith RW, *et al.* Pulmonary veno-occlusive disease in an adult following bone marrow transplantation. Case report and review of the literature. *Chest* 1996; 109: 1388–1391.
- 27 Troussard X, Bernaudin JF, Cordonnier C, *et al.* Pulmonary veno-occlusive disease after bone marrow transplantation. *Thorax* 1984; 39: 956–957.
- 28 Salzman D, Adkins DR, Craig F, *et al.* Malignancy-associated pulmonary veno-occlusive disease: report of a case following autologous bone marrow transplantation and review. *Bone Marrow Transplant* 1996; 18: 755–760.

- 29 Seguchi M, Hirabayashi N, Fujii Y, *et al.* Pulmonary hypertension associated with pulmonary occlusive vasculopathy after allogeneic bone marrow transplantation. *Transplantation* 2000; 69: 177–179.
- 30 Hackman RC, Madtes DK, Petersen FB, *et al.* Pulmonary venoocclusive disease following bone marrow transplantation. *Transplantation* 1989; 47: 989–992.
- 31 Bunte MC, Patnaik MM, Pritzker MR, *et al.* Pulmonary veno-occlusive disease following hematopoietic stem cell transplantation: a rare model of endothelial dysfunction. *Bone Marrow Transplant* 2008; 41: 677–686.
- 32 Joselson R, Warnock M. Pulmonary veno-occlusive disease after chemotherapy. *Hum Pathol* 1983; 14: 88–91.
- 33 Knight BK, Rose AG. Pulmonary veno-occlusive disease after chemotherapy. *Thorax* 1985; 40: 874–875.
- 34 Swift GL, Gibbs A, Campbell IA, *et al.* Pulmonary veno-occlusive disease and Hodgkin's lymphoma. *Eur Respir J* 1993; 6: 596–598.
- 35 Waldhorn RE, Tsou E, Smith FP, *et al.* Pulmonary veno-occlusive disease associated with microangiopathic hemolytic anemia and chemotherapy of gastric adenocarcinoma. *Med Pediatr Oncol* 1984; 12: 394–396.
- 36 DeLeve LD, Shulman HM, McDonald GB. Toxic injury to hepatic sinusoids: sinusoidal obstruction syndrome (veno-occlusive disease). *Semin Liver Dis* 2002; 22: 27–42.
- 37 McDonald GB, Hinds MS, Fisher LD, *et al.* Veno-occlusive disease of the liver and multiorgan failure after bone marrow transplantation: a cohort study of 355 patients. *Ann Intern Med* 1993; 118: 255–267.
- 38 Ranchoux B, Günther S, Quarck R, *et al.* Chemotherapy-induced pulmonary hypertension: role of alkylating agents. *Am J Pathol* 2015; 185: 356–371.
- 39 Perros F, Günther S, Ranchoux B, *et al.* Mitomycin-induced pulmonary veno-occlusive disease: evidence from human disease and animal models. *Circulation* 2015; 132: 834–847.
- 40 Steward CG, Pellier I, Mahajan A, *et al.* Severe pulmonary hypertension: a frequent complication of stem cell transplantation for malignant infantile osteopetrosis. *Br J Haematol* 2004; 124: 63–71.
- 41 Montani D, Lau EM, Descatha A, *et al.* Occupational exposure to organic solvents: a risk factor for pulmonary veno-occlusive disease. *Eur Respir J* 2015; 46: 1721–1731.
- 42 Schiess R, Senn O, Fischler M, *et al.* Tobacco smoke: a risk factor for pulmonary arterial hypertension? A case-control study. *Chest* 2010; 138: 1086–1092.
- 43 Celermajer DS, Sorensen KE, Georgakopoulos D, *et al.* Cigarette smoking is associated with dose-related and potentially reversible impairment of endothelium-dependent dilation in healthy young adults. *Circulation* 1993; 88: 2149–2155.
- 44 Wright JL, Churg A. Effect of long-term cigarette smoke exposure on pulmonary vascular structure and function in the guinea pig. *Exp Lung Res* 1991; 17: 997–1009.
- 45 Weissmann N, Grimminger F, Seeger W. Smoking: is it a risk factor for pulmonary vascular diseases? *Pulm Circ* 2012; 2: 395–396.
- 46 Johnson SR, Patsios D, Hwang DM, *et al.* Pulmonary veno-occlusive disease and scleroderma associated pulmonary hypertension. *J Rheumatol* 2006; 33: 2347–2350.
- 47 Dorfmueller P, Montani D, Humbert M. Beyond arterial remodelling: pulmonary venous and cardiac involvement in patients with systemic sclerosis-associated pulmonary arterial hypertension. *Eur Respir J* 2010; 35: 6–8.
- 48 Hoffstein V, Ranganathan N, Mullen JB. Sarcoidosis simulating pulmonary veno-occlusive disease. *Am Rev Respir Dis* 1986; 134: 809–811.
- 49 Hamada K, Teramoto S, Narita N, *et al.* Pulmonary veno-occlusive disease in pulmonary Langerhans' cell granulomatosis. *Eur Respir J* 2000; 15: 421–423.
- 50 Kokturk N, Demir N, Demircan S. Pulmonary venoocclusive disease in a patient with a history of Hashimoto's thyroiditis. *Indian J Chest Dis Allied Sci* 2005; 47: 289–292.
- 51 Günther S, Jais X, Maitre S, *et al.* Computed tomography findings of pulmonary venoocclusive disease in scleroderma patients presenting with precapillary pulmonary hypertension. *Arthritis Rheum* 2012; 64: 2995–3005.
- 52 Perros F, Montani D, Dorfmueller P, *et al.* Platelet-derived growth factor expression and function in idiopathic pulmonary arterial hypertension. *Am J Respir Crit Care Med* 2008; 178: 81–88.
- 53 Kawut SM, Assaad AM, Arcasoy SM, *et al.* Pulmonary capillary hemangiomatosis: results of gene expression analysis. *Chest* 2005; 128: Suppl., 575S–576S.
- 54 Assaad AM, Kawut SM, Arcasoy SM, *et al.* Platelet-derived growth factor is increased in pulmonary capillary hemangiomatosis. *Chest* 2007; 131: 850–855.
- 55 Overbeek MJ, Boonstra A, Voskuyl AE, *et al.* Platelet-derived growth factor receptor- β and epidermal growth factor receptor in pulmonary vasculature of systemic sclerosis-associated pulmonary arterial hypertension *versus* idiopathic pulmonary arterial hypertension and pulmonary veno-occlusive disease: a case-control study. *Arthritis Res Ther* 2011; 13: R61.
- 56 Marcos E, Fadel E, Sanchez O, *et al.* Serotonin-induced smooth muscle hyperplasia in various forms of human pulmonary hypertension. *Circ Res* 2004; 94: 1263–1270.
- 57 Montani D, Perros F, Gambaryan N, *et al.* C-kit-positive cells accumulate in remodeled vessels of idiopathic pulmonary arterial hypertension. *Am J Respir Crit Care Med* 2011; 184: 116–123.
- 58 Kradin R, Matsubara O, Mark EJ. Endothelial nitric oxide synthase expression in pulmonary capillary hemangiomatosis. *Exp Mol Pathol* 2005; 79: 194–197.
- 59 Sullivan A, Chmura K, Cool CD, *et al.* Pulmonary capillary hemangiomatosis: an immunohistochemical analysis of vascular remodeling in a fatal case. *Chest* 2005; 128: Suppl., 576S.
- 60 Perros F, Cohen-Kaminsky S, Gambaryan N, *et al.* Cytotoxic cells and granulysin in pulmonary arterial hypertension and pulmonary veno-occlusive disease. *Am J Respir Crit Care Med* 2013; 187: 189–196.
- 61 Krensky AM, Clayberger C. Biology and clinical relevance of granulysin. *Tissue Antigens* 2009; 73: 193–198.
- 62 Castilho BA, Shanmugam R, Silva RC, *et al.* Keeping the eIF2 alpha kinase Gcn2 in check. *Biochim Biophys Acta* 2014; 1843: 1948–1968.
- 63 Donnelly N, Gorman AM, Gupta S, *et al.* The eIF2 α kinases: their structures and functions. *Cell Mol Life Sci* 2013; 70: 3493–3511.
- 64 Wilson GJ, Bunpo P, Cundiff JK, *et al.* The eukaryotic initiation factor 2 kinase GCN2 protects against hepatotoxicity during asparaginase treatment. *Am J Physiol Endocrinol Metab* 2013; 305: E1124–E1133.
- 65 Lathen C, Zhang Y, Chow J, *et al.* ERG-APLNR axis controls pulmonary venule endothelial proliferation in pulmonary veno-occlusive disease. *Circulation* 2014; 130: 1179–1191.

- 66 Pietra GG, Edwards WD, Kay JM, *et al.* Histopathology of primary pulmonary hypertension. A qualitative and quantitative study of pulmonary blood vessels from 58 patients in the National Heart, Lung, and Blood Institute, Primary Pulmonary Hypertension Registry. *Circulation* 1989; 80: 1198–1206.
- 67 Wagenvoort CA. Lung biopsy specimens in the evaluation of pulmonary vascular disease. *Chest* 1980; 77: 614–625.
- 68 Wagenvoort CA, Wagenvoort N. Primary pulmonary hypertension: a pathologic study of the lung vessels in 156 clinically diagnosed cases. *Circulation* 1970; 42: 1163–1184.
- 69 Harch S, Whitford H, McLean C. Failure of medical therapy in pulmonary arterial hypertension. Is there an alternative diagnosis? *Chest* 2009; 135: 1462–1469.
- 70 Holcomb BW Jr, Loyd JE, Ely EW, *et al.* Pulmonary veno-occlusive disease: a case series and new observations. *Chest* 2000; 118: 1671–1679.
- 71 Humbert M, Sitbon O, Chaouat A, *et al.* Pulmonary arterial hypertension in France: results from a national registry. *Am J Respir Crit Care Med* 2006; 173: 1023–1030.
- 72 Badesch DB, Raskob GE, Elliott CG, *et al.* Pulmonary arterial hypertension: baseline characteristics from the REVEAL Registry. *Chest* 2010; 137: 376–387.
- 73 Lau EM, Humbert M, Celermajer DS. Early detection of pulmonary arterial hypertension. *Nat Rev Cardiol* 2015; 12: 143–155.
- 74 Humbert M, Gerry Coghlan J, Khanna D. Early detection and management of pulmonary arterial hypertension. *Eur Respir Rev* 2012; 21: 306–312.
- 75 Lau EM, Manes A, Celermajer DS, *et al.* Early detection of pulmonary vascular disease in pulmonary arterial hypertension: time to move forward. *Eur Heart J* 2011; 32: 2489–2498.
- 76 Peacock AJ, Naeije R, Rubin LJ. Pulmonary Circulation: Diseases and Their Treatment. 3rd Edn. London, CRC Press, 2011.
- 77 Collee GG, Lynch KE, Hill RD, *et al.* Bedside measurement of pulmonary capillary pressure in patients with acute respiratory failure. *Anesthesiology* 1987; 66: 614–620.
- 78 Baconnier PF, Eberhard A, Grimbert FA. Theoretical analysis of occlusion techniques for measuring pulmonary capillary pressure. *J Appl Physiol (1985)* 1992; 73: 1351–1359.
- 79 Fesler P, Pagnamenta A, Vachiery JL, *et al.* Single arterial occlusion to locate resistance in patients with pulmonary hypertension. *Eur Respir J* 2003; 21: 31–36.
- 80 Kafi SA, Melot C, Vachiery JL, *et al.* Partitioning of pulmonary vascular resistance in primary pulmonary hypertension. *J Am Coll Cardiol* 1998; 31: 1372–1376.
- 81 Montani D, Savale L, Natali D, *et al.* Long-term response to calcium-channel blockers in non-idiopathic pulmonary arterial hypertension. *Eur Heart J* 2010; 31: 1898–1907.
- 82 Sitbon O, Humbert M, Jaïs X, *et al.* Long-term response to calcium channel blockers in idiopathic pulmonary arterial hypertension. *Circulation* 2005; 111: 3105–3111.
- 83 Humbert M, Lau EM, Montani D, *et al.* Advances in therapeutic interventions for patients with pulmonary arterial hypertension. *Circulation* 2014; 130: 2189–2208.
- 84 Palmer SM, Robinson LJ, Wang A, *et al.* Massive pulmonary edema and death after prostacyclin infusion in a patient with pulmonary veno-occlusive disease. *Chest* 1998; 113: 237–240.
- 85 Dufour B, Maitre S, Humbert M, *et al.* High-resolution CT of the chest in four patients with pulmonary capillary hemangiomatosis or pulmonary venoocclusive disease. *AJR Am J Roentgenol* 1998; 171: 1321–1324.
- 86 Swensen SJ, Tashjian JH, Myers JL, *et al.* Pulmonary venoocclusive disease: CT findings in eight patients. *AJR Am J Roentgenol* 1996; 167: 937–940.
- 87 Seferian A, Helal B, Jaïs X, *et al.* Ventilation/perfusion lung scan in pulmonary veno-occlusive disease. *Eur Respir J* 2012; 40: 75–83.
- 88 Trip P, Gierd B, Bogaard HJ, *et al.* Diffusion capacity and BMPR2 mutations in pulmonary arterial hypertension. *Eur Respir J* 2014; 43: 1195–1198.
- 89 Laveneziana P, Montani D, Dorfmueller P, *et al.* Mechanisms of exertional dyspnoea in pulmonary veno-occlusive disease with EIF2AK4 mutations. *Eur Respir J* 2014; 44: 1069–1072.
- 90 Lederer H, Muggli B, Speich R, *et al.* Haemosiderin-laden sputum macrophages for diagnosis in pulmonary veno-occlusive disease. *PLoS One* 2014; 9: e115219.
- 91 Galiè N, Manes A, Negro L, *et al.* A meta-analysis of randomized controlled trials in pulmonary arterial hypertension. *Eur Heart J* 2009; 30: 394–403.
- 92 Galiè N, Corris PA, Frost A, *et al.* Updated treatment algorithm of pulmonary arterial hypertension. *J Am Coll Cardiol* 2013; 62: Suppl., D60–D72.
- 93 Humbert M, Sitbon O, Simonneau G. Treatment of pulmonary arterial hypertension. *N Engl J Med* 2004; 351: 1425–1436.
- 94 Okumura H, Nagaya N, Kyotani S, *et al.* Effects of continuous IV prostacyclin in a patient with pulmonary veno-occlusive disease. *Chest* 2002; 122: 1096–1098.
- 95 Davis LL, de Boisblanc BP, Glynn CE, *et al.* Effect of prostacyclin on microvascular pressures in a patient with pulmonary veno-occlusive disease. *Chest* 1995; 108: 1754–1756.
- 96 Resten A, Maitre S, Humbert M, *et al.* Pulmonary arterial hypertension: thin-section CT predictors of epoprostenol therapy failure. *Radiology* 2002; 222: 782–788.
- 97 Montani D, Jaïs X, Price LC, *et al.* Cautious epoprostenol therapy is a safe bridge to lung transplantation in pulmonary veno-occlusive disease. *Eur Respir J* 2009; 34: 1348–1356.
- 98 Hoeper MM, Eschenbruch C, Zink-Wohlfart C, *et al.* Effects of inhaled nitric oxide and aerosolized iloprost in pulmonary veno-occlusive disease. *Respir Med* 1999; 93: 62–64.
- 99 Kuroda T, Hirota H, Masaki M, *et al.* Sildenafil as adjunct therapy to high-dose epoprostenol in a patient with pulmonary veno-occlusive disease. *Heart Lung Circ* 2006; 15: 139–142.
- 100 Barreto AC, Franchi SM, Castro CR, *et al.* One-year follow-up of the effects of sildenafil on pulmonary arterial hypertension and veno-occlusive disease. *Braz J Med Biol Res* 2005; 38: 185–195.
- 101 Sourla E, Paspala A, Boutou A, *et al.* A case of pulmonary veno-occlusive disease: diagnostic dilemmas and therapeutic challenges. *Ther Adv Respir Dis* 2013; 7: 119–123.

- 102 Ye XQ, Yan CS, Zhang XY, *et al.* Lengthy diagnostic challenge in a rare case of pulmonary veno-occlusive disease: case report and review of the literature. *Intern Med* 2011; 50: 1323–1327.
- 103 Palazzini M, Manes A. Pulmonary veno-occlusive disease misdiagnosed as idiopathic pulmonary arterial hypertension. *Eur Respir Rev* 2009; 18: 177–180.
- 104 Creagh-Brown BC, Nicholson AG, Showkathali R, *et al.* Pulmonary veno-occlusive disease presenting with recurrent pulmonary oedema and the use of nitric oxide to predict response to sildenafil. *Thorax* 2008; 63: 933–934.
- 105 Hoeper MM, Markevych I, Spiekerkoetter E, *et al.* Goal-oriented treatment and combination therapy for pulmonary arterial hypertension. *Eur Respir J* 2005; 26: 858–863.
- 106 Galiè N, Barberà JA, Frost AE, *et al.* Initial use of ambrisentan plus tadalafil in pulmonary arterial hypertension. *N Engl J Med* 2015; 373: 834–844.
- 107 Sitbon O, Jaïs X, Savale L, *et al.* Upfront triple combination therapy in pulmonary arterial hypertension: a pilot study. *Eur Respir J* 2014; 43: 1691–1697.
- 108 Hassoun PM, Zamanian RT, Damico R, *et al.* Ambrisentan and tadalafil up-front combination therapy in scleroderma-associated pulmonary arterial hypertension. *Am J Respir Crit Care Med* 2015; 192: 1102–1110.
- 109 Montani D, Jaïs X, Dorfmueller P, *et al.* Goal-oriented therapy in pulmonary veno-occlusive disease: a word of caution. *Eur Respir J* 2009; 34: 1204–1206.
- 110 Wille KM, Sharma NS, Kulkarni T, *et al.* Characteristics of patients with pulmonary venoocclusive disease awaiting transplantation. *Ann Am Thorac Soc* 2014; 11: 1411–1418.